Apostolopoulos, Par
APOSTOLOPOULOS,PARIS
MRN: 52415297 KAPLA, WILLIAM J
5/17/1974 42 yrs
SEX: M
MEDS,LABS CSN: 861562823 5/15/2017
403272100

Sutter Health
CPMC
We Plus You

ABDOMEN ULTRASOUND

Indication for study: 3yrs of intermittent unpredictable Date of Study 05/15/17
Clinical Information: aching pain right lateral abd radiating to right upper lumbar region Comparison: NA

(Check Box if visualized and normal. Comment on all findings)



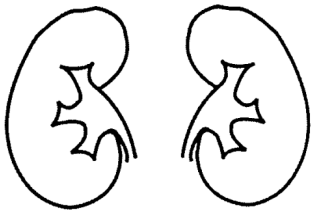
☐ Liver Size: 14.2 cm
☑ Smooth ☐ Nodular
Echotexture/Heterogeneity: (NL) / Hetero
Echogenicity: (NL) / Increased
☑ Lv/Kid Interface Image Taken
Image # 19207

☑ Biliary Ducts Diameter 4.1 mm

☑ GB ☑ Neck ☑ Body / Fundus
Pericholecystic Fluid Y / (N)
Murphy's sign + / (--)
Wall: 1.8 mm's
Hypervascular + / (--)

☑ Portal Vein Diameter 11.2 mm hepatopetal

☐ Pancreas not observed



☑ Spleen Length 9.7 cm

☑ Right Kidney Length 11.4 cm

☑ Left Kidney Length 11.2 cm

☑ Aorta Prx 2.5 cm Mid 2.0 cm Dst 1.8 cm
Plq Y / (N)
☑ IVC
Ascites: (Patent) None Mild Moderate Severe Pelvic/Culdesac

Other:

Sonographer: _____

Technologist worksheet. Radiologist interpretation may differ. Please see radiologist report for final interpretation

RH 2.13.17